

Dissected Fetal Pig Anatomy ID

Worksheet – Answer Key

Fill in the Blanks: Using your understanding of the Fetal Pig Anatomy match the numbers in each picture with the correct name for that anatomy part. Write down the correct name with the corresponding numbered blank.

External Anatomy:

1. Eyes
2. Mouth
3. Snout
4. Nares
5. Pinnae (ears)
6. Neck
7. Trunk
8. Umbilical cord
9. Teats
10. Tail



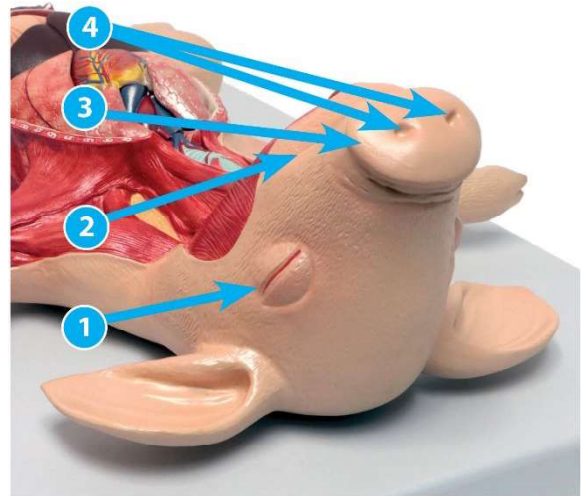

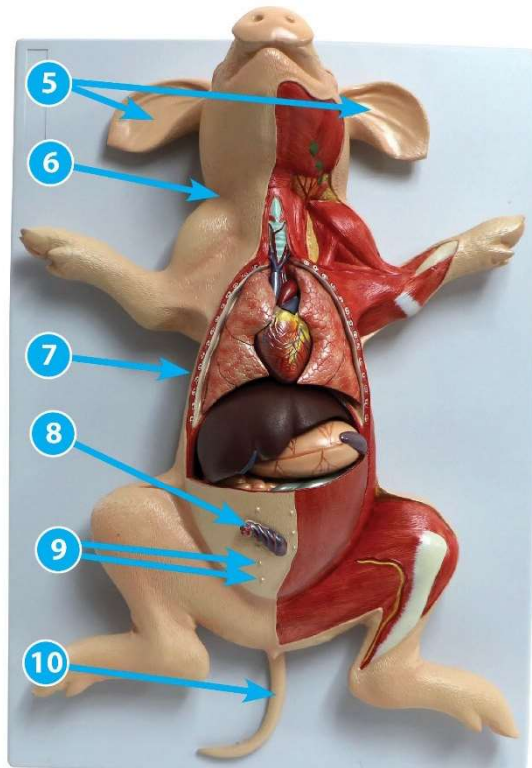

Dissected Fetal Pig Curriculum

Thoracic Region:

1. Larynx
2. Trachea
3. Ribs
4. Lungs
5. Heart
6. Diaphragm



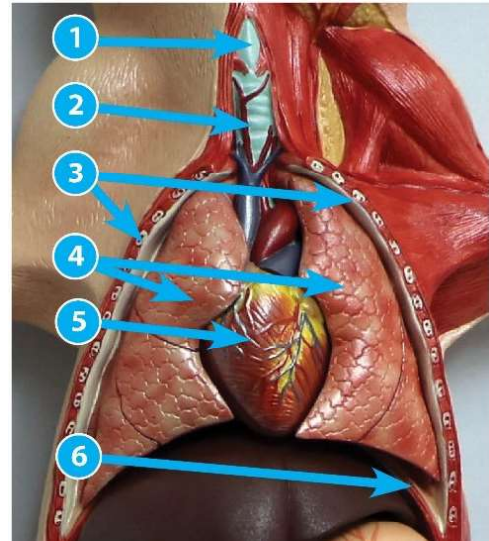

Cardiovascular System:

1. Heart
2. Aorta
3. Vena Cava



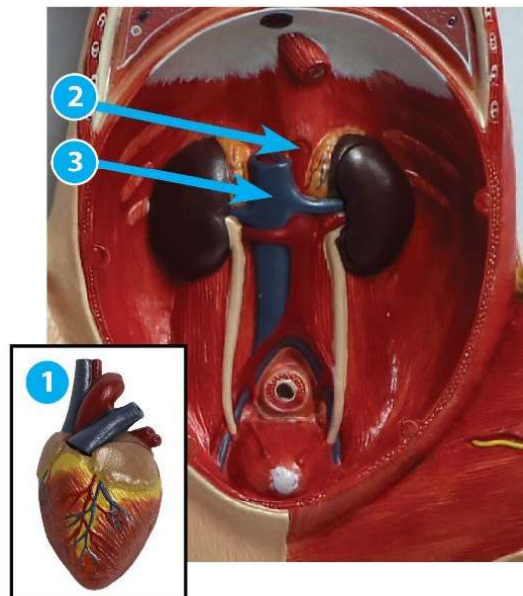

Digestive System:

1. Duodenum
2. Small Intestine
3. Large Intestine
4. Rectum

